Follicule primaire



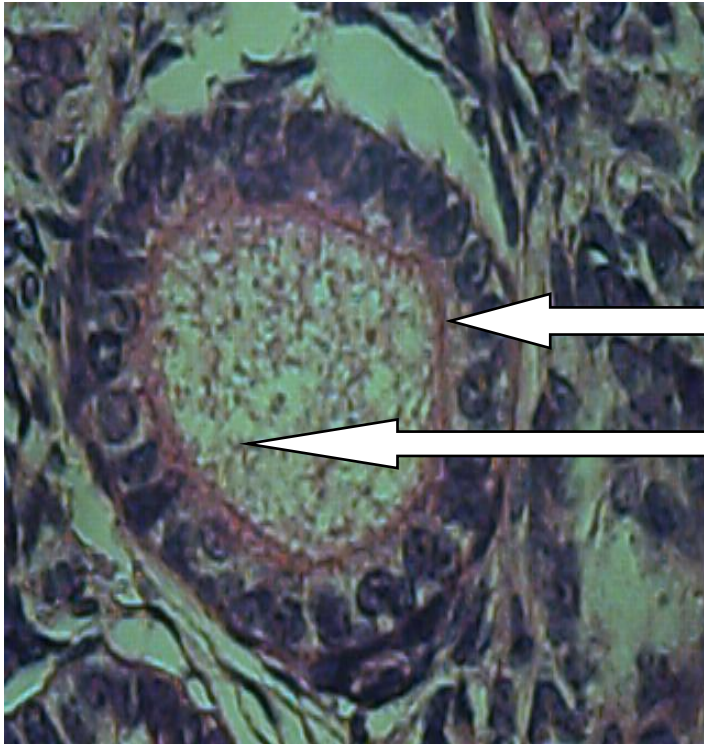

Cellule folliculaire

Ovocyte

Follicule Secondaire



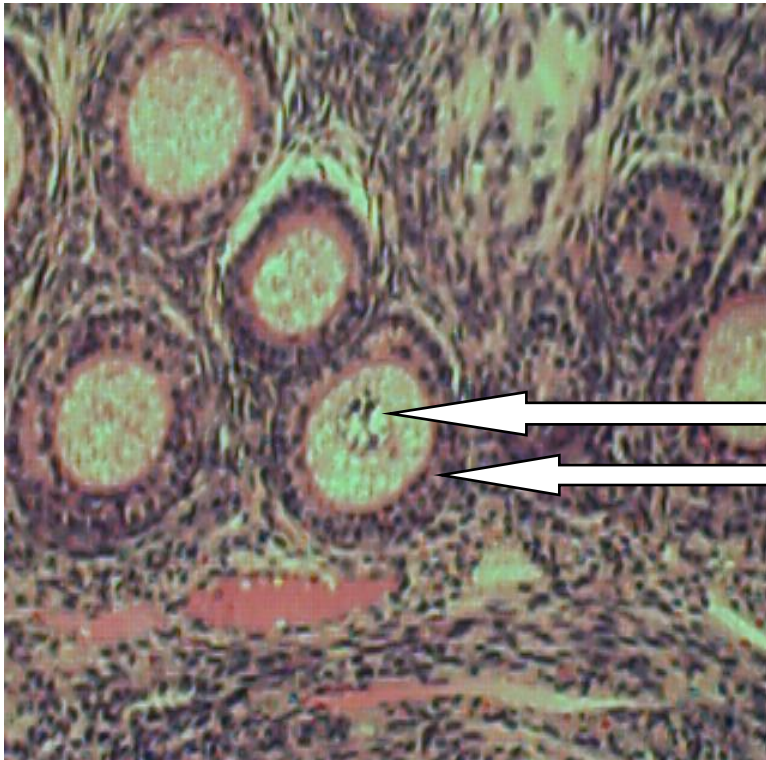

Ovocyte

Cellule folliculaire

Follicule primordial

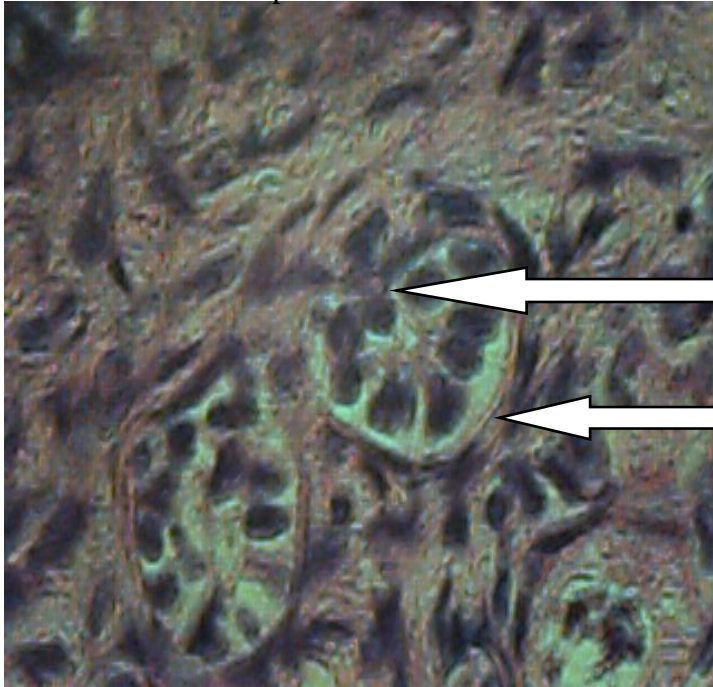

Ovocyte

Cellule
folliculaire

Follicule mur



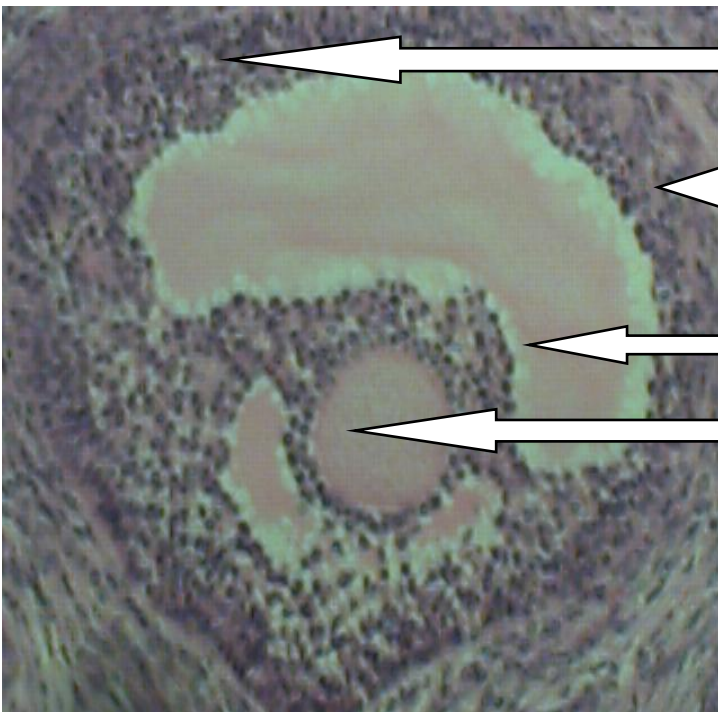

Granulosa



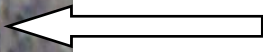

Thèques

Cavité



Ovule

Follicule cavitaire



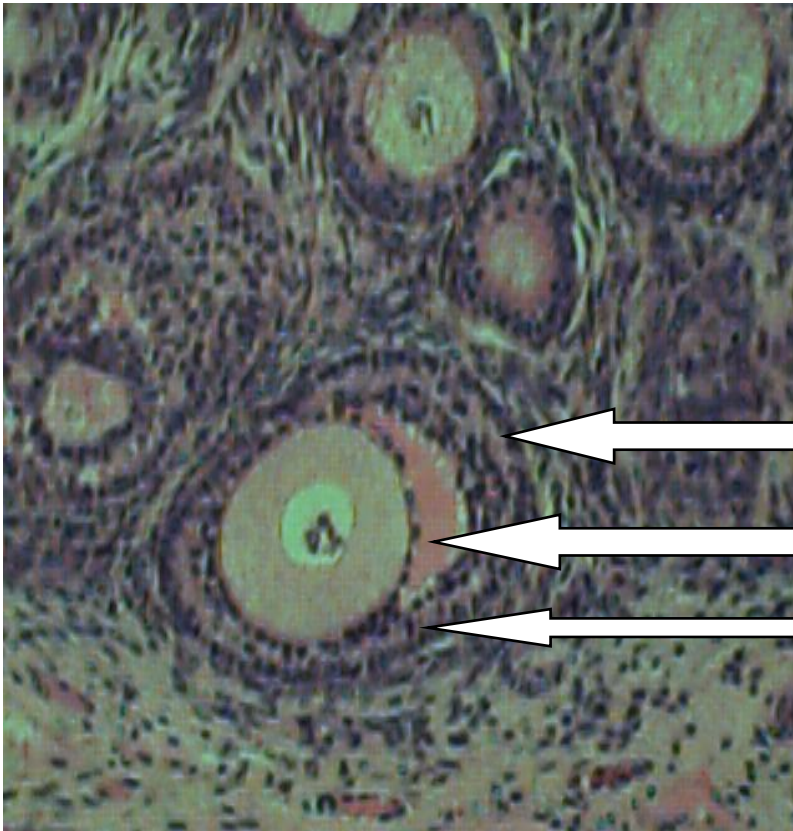

Thèques

Cavité

Granulosa