Cellule Foll.
Ovocyte

Cellule Primordial



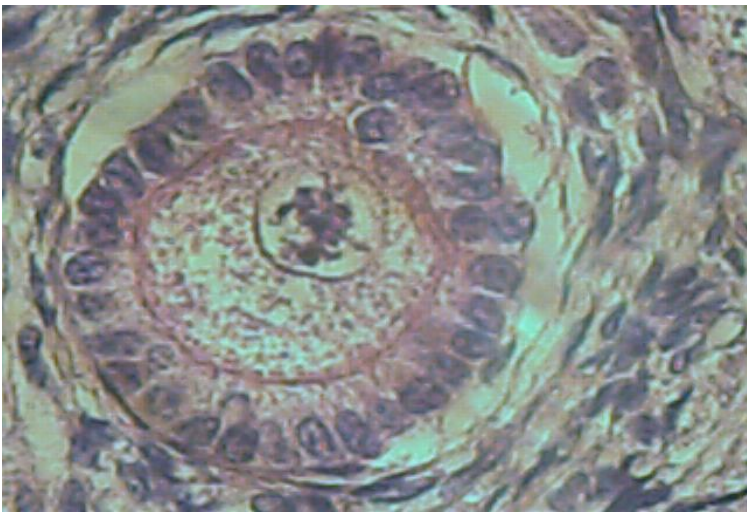

Follicule Pimaire



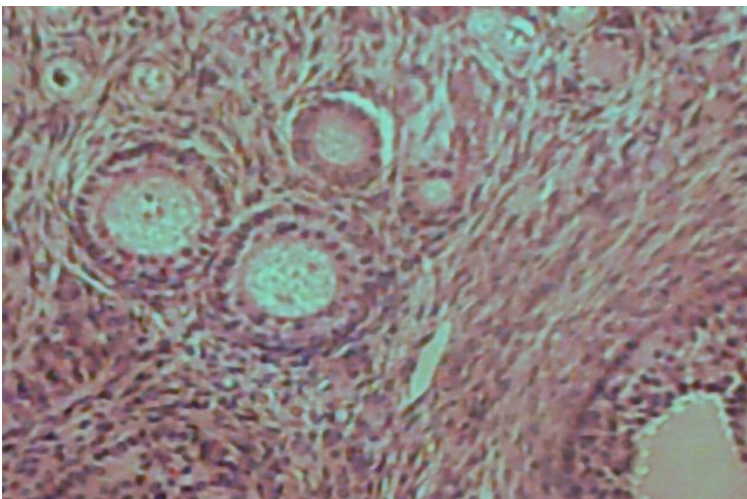

Follicule secondaire



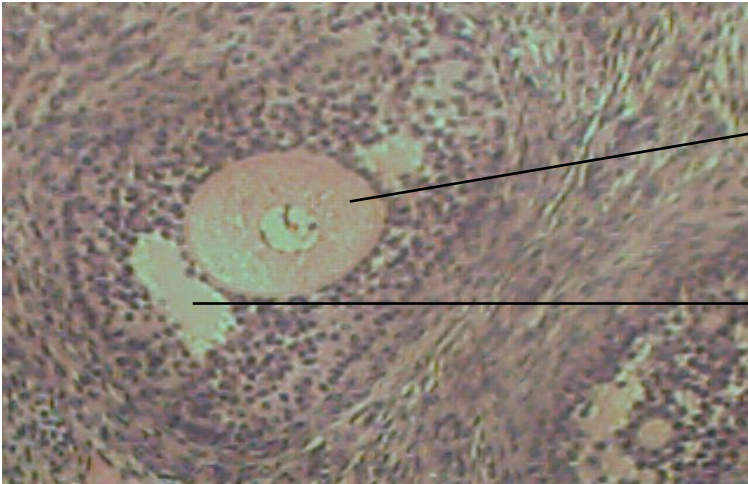

~~Granulosa~~

Cavité

Follicule Cavitaire



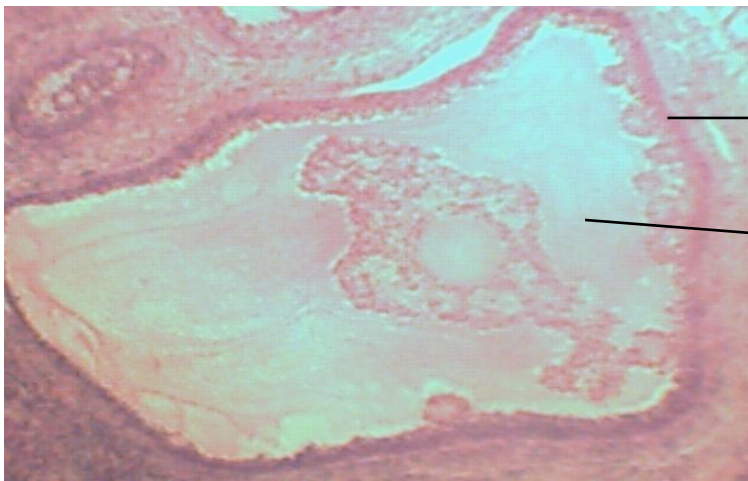

Thèques

Cavité

Follicule mûr

Tauvel Pierre Magnan Charlotte