Follicule Primordial



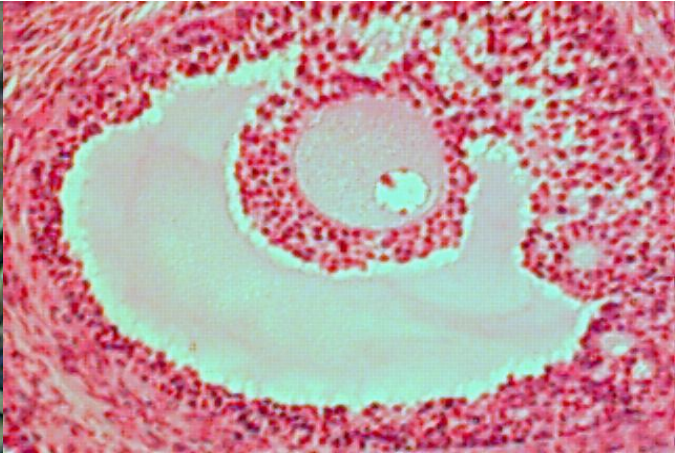

Follicule de De graff



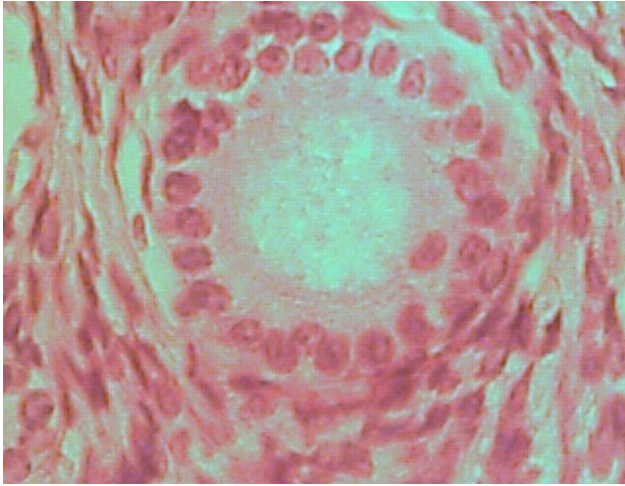

Follicules Primaire



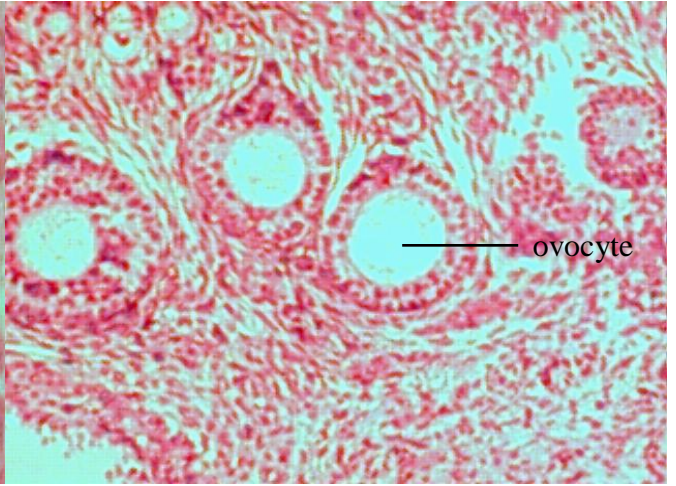

Follicules Secondaires



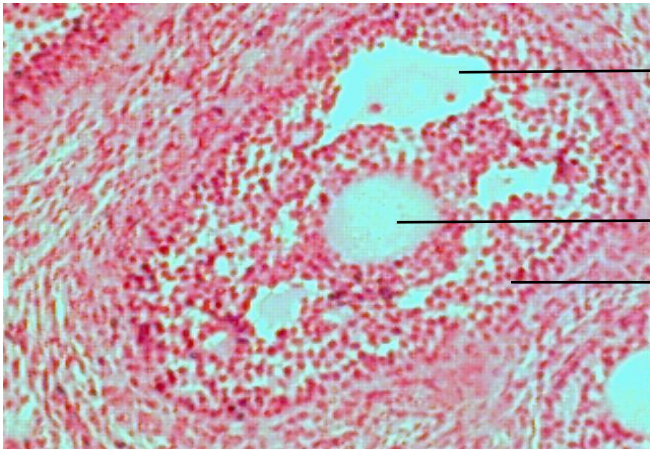

follicules cavitaires

cavité

ovocyte

Granulosa

manque des légendes et les objectifs utilisés



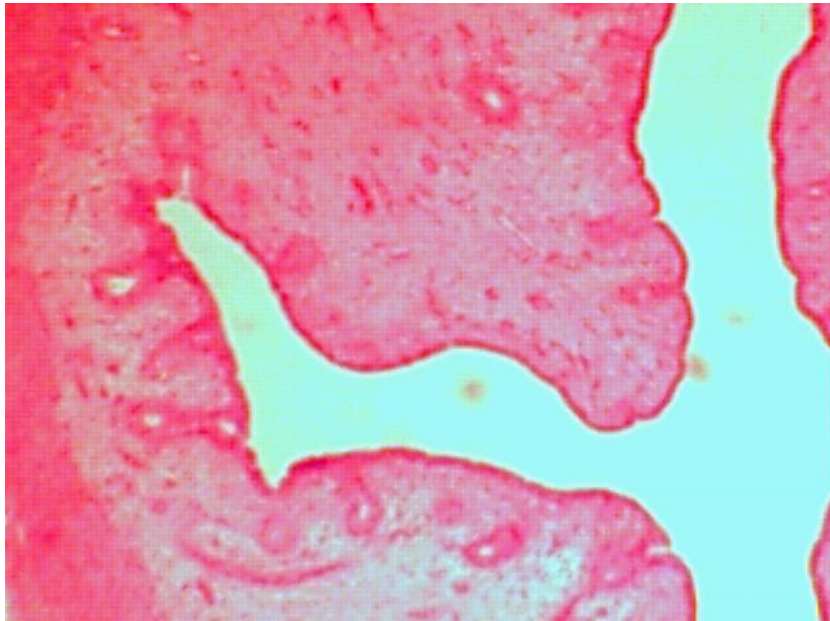

Muqueuse utérine en phase folliculaire



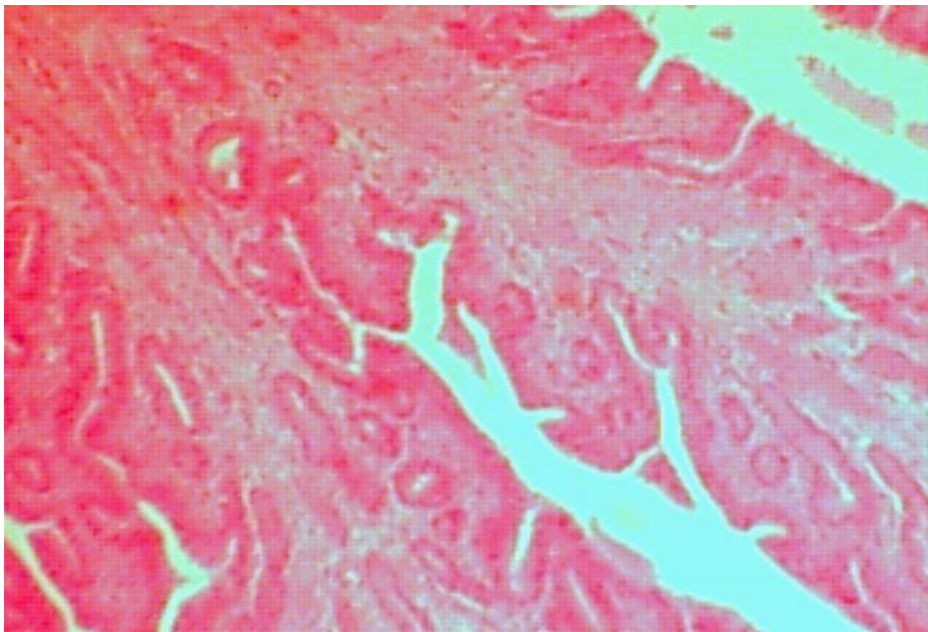

Muqueuse utérine en phase lutéinique : dentelle utérine.